

Multiligament Knee Injuries in Older Adolescents

A 2-Year Minimum Follow-up Study

Jonathan A. Godin,*† MD, MBA, Mark E. Cinque,† MS, Jonas Pogorzelski,† MD, MHBA, Gilbert Moatshe,*†§ MD, Jorge Chahla,† MD, PhD, and Robert F. LaPrade,*†| MD, PhD *Investigation performed at Steadman Philippon Research Institute, Vail, Colorado, USA*

Background: Multiligament knee injuries cause significant functional impairment. Adults undergoing anatomic reconstruction of multiligament knee injuries have excellent outcomes postoperatively. However, less is known about the outcomes in adolescent patients following multiligament reconstruction.

Purpose/Hypothesis: We aimed to assess patient outcomes and failure rates following unstaged multiligament reconstruction in an adolescent population at a minimum 2-year follow-up. We hypothesized that outcomes of multiligament reconstruction in these patients would be comparable to previously reported outcomes in the adult population.

Study Design: Case series; Level of evidence, 4.

Methods: The study included patients who had undergone multiligament knee reconstruction at 19 years of age or younger and had at least 2 years of follow-up. All procedures were performed by the same surgeon. Exclusion criteria included patient age 14 years or younger at the time of surgery, open physes, prior ipsilateral meniscal or knee ligament surgery, or a tibial plateau fracture at the time of injury. Multiligament reconstruction was defined as a reconstruction of at least 1 cruciate ligament and at least 1 component of the posterolateral corner or the medial knee. Patients were evaluated according to Lysholm score, Tegner score, Short Form–12 physical component summary (SF-12 PCS), Western Ontario and McMaster Universities Osteoarthritis Index (WOMAC) score, and postoperative patient satisfaction.

Results: Twenty patients (mean age, 17.7 years; mean follow-up, 37.1 months) were included in this study. No patient required additional ligament surgery after the index surgery because of graft failure. The median preoperative Lysholm score was 49.5 (range, 18-90), and the median postoperative Lysholm score was 86 (range, 44-100) (P < .001). The median preoperative Tegner activity score was 2 (range, 0-9), and the median postoperative Tegner activity score was 6 (range, 2-10) (P = .012). The median SF-12 PCS improved from 40.5 preoperatively to a median of 56.1 postoperatively (P < .001). WOMAC total score improved from a median of 26.5 preoperatively to a median of 2 postoperatively (P < .001). Median postoperative patient satisfaction was 10 (range, 5-10).

Conclusion: Single-stage multiligament knee reconstruction is a reliable procedure that improves knee function at 2-year follow-up in adolescent patients. Patient satisfaction was excellent, but longer follow-up in a larger series of patients is required to determine the long-term benefits of multiligament reconstruction in this patient population.

Keywords: adolescent; multiligament knee injuries; outcomes

[∥]Address correspondence to [∥]Robert F. LaPrade, MD, PhD, Steadman Philippon Research Institute, 181 W Meadow Dr, Suite 1000, Vail, CO 81657, USA (e-mail: drlaprade@sprivail.org).

One or more of the authors has declared the following potential conflict of interest or source of funding: R.F.L. receives royalties from Arthrex and Smith & Nephew; is a paid consultant for Arthrex, Ossur, and Smith & Nephew; and receives research support from Arthrex, Smith & Nephew, Linvatec, and Ossur.

Ethical approval for this study was obtained from Vail Valley Medical Center Institutional Review Board.

The Orthopaedic Journal of Sports Medicine, 5(9), 2325967117727717 DOI: 10.1177/2325967117727717 © The Author(s) 2017

Multiligament knee injuries constitute a challenging subset of orthopaedic injuries that can cause significant functional impairment and long-term sequelae, especially in the adolescent population. ^{24,48} Adolescents comprise a unique, challenging subset of patients for a number of reasons. Growth disturbance can occur after ligamentous knee surgery in children and can include genu recurvatum due to tibial tubercle apophyseal arrest, as well as limb length discrepancy and angular deformity due to physeal arrest or overgrowth. Anatomically, adolescents have decreased intercondylar notch width, increased posterior tibial slope, increased anterior pelvic tilt, increased femoral anteversion, and increased quadriceps angle. ^{7,44,50,54,55} Biomechanically, adolescents, especially females, demonstrate increased knee abduction angles, limited dynamic knee

This open-access article is published and distributed under the Creative Commons Attribution - NonCommercial - No Derivatives License (http://creativecommons.org/licenses/by-nc-nd/3.0/), which permits the noncommercial use, distribution, and reproduction of the article in any medium, provided the original author and source are credited. You may not alter, transform, or build upon this article without the permission of the Author(s). For reprints and permission queries, please visit SAGE's website at http://www.sagepub.com/journalsPermissions.nav.

^{*}The Steadman Clinic, Vail, Colorado, USA.

[†] Steadman Philippon Research Institute, Vail, Colorado, USA.

[‡]Oslo University Hospital, Oslo, Norway.

 $[\]S$ OSTRC, The Norwegian School of Sports Sciences, Oslo, Norway.

flexion, and asymmetrical landing.⁵³ Hormonally, sex hormone receptors within the anterior cruciate ligament (ACL), including those for estrogen, testosterone, and relaxin, may alter the biomechanical properties of the ACL, thereby increasing the risk of injury.⁸ Psychologically, the ability to adhere to requirements and restrictions inherent to long-lasting rehabilitation programs is more challenging for adolescents.⁹

The incidence of multiligament knee injuries and the outcomes following multiligament reconstruction in the adolescent population are lacking. Multiligament injuries were initially reported to occur at a rate of fewer than 0.0125 events per 100 patient-years, with most studies reporting on the adult population. ^{15,21,46} However, more recently, Arom et al² reported a higher incidence of knee dislocations, which were used as a surrogate for multiligament knee injuries (0.072 events per 100 patient-years) using a national database. This reported increase may be due to a better understanding of multiligament knee injury and improved objective diagnostic methods.

Higher failure rates and consequently poorer subjective and objective outcomes have been reported after repairs of the cruciate and collateral ligaments; therefore, anatomic reconstruction of all ligamentous structures is recommended. ^{22,37,38} An unstaged procedure is advocated when possible to minimize the risk of graft failure and to allow for early range of motion. Numerous anatomic and nonanatomic techniques have been described for each individual reconstruction; in general, anatomic reconstructions are preferred because they restore nearnative knee biomechanics and have been validated to improve patient outcomes and objective radiographic measurements. ^{30,32,58}

With participation in youth sports near record numbers, the identification, diagnosis, and treatment of pediatric ACL injuries have increased nearly 10-fold. Despite the increasing incidence of ACL injuries, multiligament knee injuries in the adolescent population are scarce, and thus the literature on indications, surgical timing, outcomes, and complications is limited.

The purpose of this study was to assess patient outcomes and failure rates following unstaged multiligament reconstruction in the adolescent population at a minimum 2 years of follow-up. We hypothesized that outcomes of multiligament reconstruction in this subset of patients would be comparable to previously reported outcomes in the adult population.

METHODS

Study Design

This study was approved by the institutional review board of Vail Valley Medical Center. A prospectively collected, institution-based patient outcomes database was searched retrospectively. Inclusion criteria were as follows: patients who sustained a multiligament knee injury; subsequently

Sex	14 males, 6 females
Mean age at surgery	17.7 years (range, 14-19)
Mean body mass index	25.7 (range, 20.8-31.5)
Laterality	Left, 11; right, 9

underwent multiligament reconstruction performed by a single surgeon at the age of 19 years or younger; and had at least 2 years of follow-up. The upper limit of 19 years of age was selected to reflect the World Health Organization's definition of adolescence. Patients were excluded from this study if they had open physes, were younger than 14 years at the time of surgery, underwent prior ipsilateral meniscal or knee ligament surgery, or sustained a tibial plateau fracture at the time of injury. For the purpose of this study, multiligament reconstruction was defined as a reconstruction of at least 1 cruciate ligament (ACL, posterior cruciate ligament [PCL]) and at least 1 component of the posterolateral corner (PLC) or the posteromedial knee. Failure was defined as any patient requiring additional ligament surgery after the index multiligament reconstruction.

Patient Demographics

Our data query yielded 20 patients. Demographic characteristics, including patient age, sex, and body mass index, were recorded (Table 1). Stress radiographs (Figures 1 and 2) and magnetic resonance imaging were obtained for every patient to assess the extent of the injury and identify associated pathologic features. ^{17,20,27,29}

For medial collateral ligament (MCL) injuries, as assessed with a valgus stress test, a side-to-side difference of <3.2 mm was considered normal or a partial tear, a difference of 3.2 to <9.8 mm was considered a complete superficial MCL (sMCL) tear, and a difference of >9.8 mm was considered a complete tear of all medial structures.²⁷ For fibular collateral ligament (FCL) injuries, as assessed with a varus stress test, a side-to-side difference of <2.7 mm was considered normal or a partial tear, a difference of 2.7 to <4 mm was considered an isolated FCL tear, and a difference of >4 mm considered a complete PLC injury. Patients with a \geq 3.2 mm side-to-side difference of medial gapping on valgus stress testing or a ≥ 2.7 mm side-to-side difference of lateral opening on varus stress testing compared with the normal contralateral knee were deemed operative candidates for MCL and FCL reconstruction, respectively. Three patients had collateral ligament bony avulsions (2 MCL, 1 FCL) that were repaired. Intraoperative meniscal tear side (medial or lateral) and zone (red, red-white, and white-white) were noted. Chondral defect grade and location were also documented at the time of surgery; defects were graded from 1 to 4 based on the Outerbridge classification system. 45 Grade 1 entailed softening and swelling of cartilage; grade 2, a partial-thickness defect <13 mm in diameter; grade 3, a defect >13 mm in diameter; and grade 4, erosion of cartilage down to the subchondral bone.

[§]References 14, 16, 19, 33, 34, 39, 47, 51.

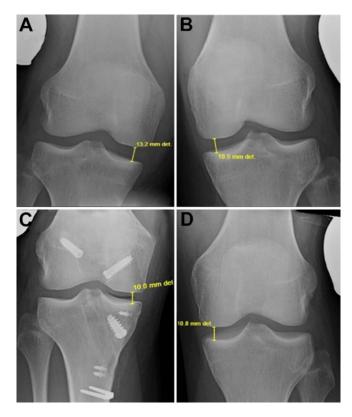

Figure 1. (A, B) Preoperative valgus stress views demonstrating increased medial joint space widening due to a medial collateral ligament tear. (C, D) Postoperative valgus stress views show symmetric medial opening.

Subjective Patient Outcomes

Preoperatively and at a minimum of 2 years following the index surgery, patients were administered a subjective questionnaire that included the following clinical outcome measures: Lysholm score, Short Form-12 (SF-12) physical component summary (PCS) and mental health component summary (MCS), Tegner activity scale, and patient satisfaction rating (measured on a 1-10 scale with 10 being very satisfied and 1 being very unsatisfied). The Western Ontario and McMaster Universities Osteoarthritis Index (WOMAC) pain, stiffness, and total scores were also collected.

Surgical Technique

Patients were placed in the supine position on the operating table, and the operative leg was placed in a leg holder. Anatomic-based reconstructions of the cruciate ligaments, FCL, PLC, and posteromedial knee were performed according to previously reported techniques. As previously described, all extra-articular work for medial or posterolateral structure injury (structure identification, reconstruction tunnel reaming, and graft passing suture placement) was performed first to identify the injured structures prior to fluid extravasation from arthroscopy. 3,4,14,49 Next, cruciate ligament femoral tunnel reaming and passing suture placement were performed. This was followed by any indicated meniscal repair or meniscectomy, cartilage procedure(s), and then cruciate ligament tibial tunnel reaming and graft passage. The ligament reconstructions were fixed in the following order: PCL, FCL/PLC, ACL, and sMCL.

Rehabilitation

Postoperative recovery after a multiligament reconstruction procedure typically requires 9 to 12 months of rehabilitation prior to returning to full activities. Physical therapy was initiated on postoperative day 1 and focused on early quadriceps muscle activation and assisted knee flexion from 0° to 90°. In the acute phase, patients were treated with a brace, and limited range of motion exercises were initiated. Starting 2 weeks postoperatively, knee flexion was increased to full motion as tolerated. Patients who had injuries involving the PCL were placed in a dynamic PCL brace (Rebound PCL brace; Ossur) between postoperative days 3 and 5, and the PCL brace was used for 9 to 12 months. If the PCL was not involved, a knee immobilizer was used for 6 weeks, and then an ACL brace (Ossur CTi) was used for the first 6 months postoperatively. At 6 weeks postoperatively, weightbearing was initiated along with the use of a low-resistance stationary bike and 25% body weight leg presses to a maximum of 70° of knee flexion. Once the patient developed good dynamic neuromuscular control without any pain, he or she was allowed to progress to functional sport-specific exercises. Cast immobilization was not used in any of the patients. Return to athletic activities was allowed after a minimum of 9 to 12 months depending on the progression of the rehabilitation. Once the patient developed good dynamic neuromuscular control without any pain, he or she was allowed to progress to functional sport-specific exercises. When functional sportspecific exercises could be performed without pain and with good neuromuscular control as evaluated by a physical therapist, the patients were allowed to return to athletic activities.

Statistical Analysis

All scores were nonnormally distributed. Therefore, preoperative and postoperative scores were compared by use of Wilcoxon tests. Parametric and nonparametric statistical analysis was performed with the SPSS software package (version 11.0; SPSS Inc). All reported P values are 2-tailed, with a level of P < .05 indicating statistical significance.

RESULTS

The average patient age at the time of surgery was 17.7 years (range, 14-19 years). The mean follow-up time was 37.1 months (range, 24-67 months). The mean time interval between injury and surgery was 34.6 weeks (range, 1 day to 3 years). Nine patients were treated in the acute phase

References 5, 6, 18, 28, 30, 31, 35, 36, 41, 52, 57.

Figure 2. (A) Preoperative posterior cruciate ligament (PCL) kneeling stress radiographs demonstrating a side-to-side difference of 18 mm of increased posterior tibial translation, which is correlated with a complete PCL injury. (B) Postoperative PCL kneeling stress radiographs demonstrating –0.6 mm side-to-side difference of posterior tibial translation. The negative sign shows that the operated side has 0.6 mm less posterior tibial translation compared with the normal, uninjured side.

(<6 weeks from injury), while 11 were treated in the chronic phase (>6 weeks from injury). Eighteen patients sustained low-energy sports-related injuries, while 2 patients sustained high-energy motor vehicle injuries. Five patients had combined ACL/MCL tears, 6 patients had combined ACL/FCL tears, 1 patient had a combined PCL/MCL tear, 3 patients had combined ACL/MCL/PCL tears, 1 patient had a combined ACL/PCL/FCL/popliteus tendon tear, 1 patient had a combined ACL/MCL/FCL tear, 1 patient had a combined PCL/ FCL tear, 1 patient had a combined PCL/popliteus tendon tear, and 1 patient had a combined ACL/PCL/FCL tear. One patient had a popliteal artery bypass surgery prior to the index multiligament reconstruction. At final follow-up, all but 1 patient had returned to the same level of sport as before injury with or without use of a brace. One patient continued to be limited by pain and swelling during activity. Specific tear patterns and location data are shown in Table 2.

Concomitant Injuries

Seven patients had chondral defects at the time of surgery. The location and grade of chondral defects are reported in Table 2. All patients with chondral defects were treated with chondroplasty. Eleven patients had meniscal tears (2 medial meniscus, 6 lateral meniscus, and 3 bicompartmental menisci) confirmed at the time of surgery. Six patients underwent meniscal repair, and 5 patients underwent partial meniscectomy. Two patients underwent proximal tibial osteotomies in a staged fashion prior to ligamentous reconstruction. Specifically, 1 patient presented 8 months after initial injury and 5 months following ACL reconstruction with severe genu recurvatum (10

cm increased side-to-side heel height) and significant varus stress gapping at both full extension and 30° of flexion. Physical examination and imaging demonstrated ACL graft rupture, MCL tear, PCL tear, genu varus alignment (with the weightbearing axis crossing the tibial plateau at the 24.6% mechanical axis line from medial to lateral), and a grade 3 PLC injury based on varus stress radiographs. The patient underwent a proximal medial tibial opening wedge osteotomy followed by reconstructions of the ACL, PCL, PLC, and sMCL 7 months later. The other patient presented 4 years after initial injury and 2 years after reinjury. He had previously undergone an ACL reconstruction. Examination and imaging revealed an 8.5-cm heel height indicative of severe genu recurvatum, severe valgus malalignment, a flat tibial sagittal plane tibial slope of 3°, a grade 3 PLC injury based on varus stress radiographs, and ACL graft rupture. The patient underwent a proximal tibial anterolateral opening wedge osteotomy followed by reconstructions of the ACL and PLC 9 months later.

Patient-Reported Outcomes

The median Lysholm score was 49.5 preoperatively and 86 postoperatively (P < .001). The median Tegner activity score was 2 preoperatively and 6 postoperatively (P = .012). The SF-12 PCS improved from a median of 40.5 preoperatively to 56.1 postoperatively (P = .0008). WOMAC total score improved from a median of 26.5 preoperatively to 2 postoperatively (P < .001). Median patient satisfaction with outcome was 10 (range, 7-10). The improvements in Lysholm, Tegner, SF-12 PCS, and all WOMAC scores from

Summary of Injury and Intraoperative Findings ^a															
Patient No.	Age,	Sex	Knee	Ligament Injury Pattern	ACL		PCL		sMCL		FCL		M : 1		
					Grade^b	Reconstruction (Graft)	$Grade^c$	Reconstruction (Graft)	$Grade^d$	Reconstruction (Graft)	Grade^e	Reconstruction (Graft)	Meniscal Pathology Zone	Meniscal Repair	Chondral Defect, Grade ^f (Location)
1	19	F	L	ACL, PCL, FCL, popliteus	3	Yes (PT)	4	Yes (ALB, Achilles; PMB, tibialis anterior)	Normal	NA	3	Yes (HS)	None	NA	None
2	17	F	L	PCL, FCL	Normal	NA	4	Yes (ALB, Achilles; PMB, tibialis anterior)	Normal	NA	3	Yes	None	NA	None
3	18	M	L	PCL, popliteus	Normal	NA	3	Yes (ALB, Achilles; PMB, tibialis anterior)	Normal	NA	3	Yes (HS)	MM, W/W	Partial meniscectomy	None
4	18	M	L	ACL, sMCL	3	Yes (PT)	Normal	NA	3	Yes (HS)	Normal	NA	LM, W/W	IO repair	None
5	15	F	L	ACL, FCL	3	Yes (PT)	Normal	NA	Normal	NA	3	Yes (HS)	Normal	NA	2 (patella)
6	18	M	R	ACL, sMCL	3	Yes (PT)	Normal	NA	3	Yes (HS)	Normal	NA	LM, W/R	Partial meniscectomy	3 (LFC)
7	17	M	R	ACL, sMCL	3	Yes (PT)	Normal	NA	2	None	Normal	NA	MM, W/R LM, W/W	IO repair Partial meniscectomy	None
8	18	M	L	ACL, FCL	3	Yes (PT)	Normal	NA	Normal	NA	3	Yes (HS)	LM, W/R	Partial meniscectomy	3 (LFC)
9	19	M	L	ACL, PCL, FCL	3	Yes (PT)	3	Yes (ALB, Achilles; PMB, tibialis anterior)	Normal	NA	3	No	Normal	NA	3 (LTP)
10	16	M	L	ACL, sMCL	3	Yes (PT)	Normal	NA	3	Yes (HS)	Normal	NA	Normal	NA	None
11	19	M	L	ACL, sMCL, FCL	3	Yes (PT)	Normal	NA	3	Yes (HS)	3	Yes (HS)	MM, R/R LM, W/R	IO repair IO repair	None
12	19	F	R	ACL, FCL	3	Yes (PT)	Normal	NA	Normal	NA	3	Yes (HS)	Normal	NA	4 (LFC) 3 (LTP)
13	18	M	R	ACL, FCL	3	Yes (PT)	Normal	NA	Normal	NA	3	No	LM, R/R	No	None
14	18	M	R	ACL, sMCL, PCL	3	Yes (PT)	4	Yes (ALB, Achilles; PMB, tibialis anterior)	3	Yes (HS)	Normal	NA	LM, W/W	Partial meniscectomy	None
15	16	M	L	ACL, sMCL	3	Yes (PT)	Normal		3	Yes (HS)	Normal	NA	MM, R/R	IO repair	None
16	15	M	R	ACL, sMCL,	3	Yes (PT)	4	Yes (ALB, Achilles;	3	Yes (HS)	Normal		MM, R/R	IO repair	None
				PCL				PMB, tibialis anterior)					LM, R/R	No	
17	18	M	R	sMCL, PCL	Normal	NA	4	Yes (ALB, Achilles; PMB, tibialis anterior)	3	Yes (HS)	Normal	NA	Normal	NA	3 (patella)
18	19	F	R	ACL, FCL	3	Yes (PT)	Normal	NA	Normal	NA	3	Yes (HS)	LM, R/R	IO repair	None
19	18	M	R	ACL, sMCL,	3	Yes (PT)	4	Yes (ALB, Achilles;	3	Yes (HS)	Normal	NA	Normal	NA	None

TABLE 2
Summary of Injury and Intrapprative Findings'

^aAchilles, Achilles allograft; ACL, anterior cruciate ligament; ALB, anterolateral bundle; F, female; FCL, fibular collateral ligament; HS, hamstring tendon autograft; IO, inside-out; L, left; LFC, lateral femoral condyle; LM, lateral meniscus; LTP, lateral tibial plateau; M, male; sMCL, superficial medial collateral ligament; MM, medial meniscus; NA, not applicable; PCL, posterior cruciate ligament; PMB, posteromedial bundle; PT, patellar tendon; R, right; R/R, red-red zone of meniscus; W/R, white-red zone; W/W, white-white zone; tibialis anterior, tibialis anterior tendon allograft.

Normal NA

PMB, tibialis

Normal NA

^bBased on Lachman test grading: 1 = no anterior tibial translation; 2 = isolated ACL tear; 3 = ACL tear with secondary restraint injury; 4 = anterior dislocation.

 c Grading system based on posterior stress radiographs: normal or 1-2 (partial PCL tear) = 0-7 mm side-to-side difference; 3 = 8-11 mm side-to-side difference; 4 = >12 mm side-to-side difference.

 ${}^d \text{Grading system based on valgus stress radiographs: normal or 1-2 (partial sMCL tear)} = < 3.2 \text{ mm side-to-side difference; 3 (complete sMCL tear)} = 3.2 \text{ mm side-to-side difference}; 3 (complete sMCL tear) = 3.2 \text{ mm side-to-side difference}; 3 (complete sMCL tear) = 3.2 \text{ mm side-to-side difference}; 3 (complete sMCL tear) = 3.2 \text{ mm side-to-side difference}; 3 (complete sMCL tear) = 3.2 \text{ mm side-to-side difference}; 3 (complete sMCL tear) = 3.2 \text{ mm side-to-side difference}; 3 (complete sMCL tear) = 3.2 \text{ mm side-to-side difference}; 3 (complete sMCL tear) = 3.2 \text{ mm side-to-side difference}; 3 (complete sMCL tear) = 3.2 \text{ mm side-to-side difference}; 3 (complete sMCL tear) = 3.2 \text{ mm side-to-side difference}; 3 (complete sMCL tear) = 3.2 \text{ mm side-to-side difference}; 3 (complete sMCL tear) = 3.2 \text{ mm side-to-side difference}; 3 (complete sMCL tear) = 3.2 \text{ mm side-to-side difference}; 3 (complete sMCL tear) = 3.2 \text{ mm side-to-side difference}; 3 (complete sMCL tear) = 3.2 \text{ mm side-to-side difference}; 3 (complete sMCL tear) = 3.2 \text{ mm side-to-side difference}; 3 (complete sMCL tear) = 3.2 \text{ mm side-to-side difference}; 3 (complete sMCL tear) = 3.2 \text{ mm side-to-side difference}; 3 (complete sMCL tear) = 3.2 \text{ mm side-to-side difference}; 3 (complete sMCL tear) = 3.2 \text{ mm side-to-side difference}; 3 (complete sMCL tear) = 3.2 \text{ mm side-to-side difference}; 3 (complete sMCL tear) = 3.2 \text{ mm side-to-side difference}; 3 (complete sMCL tear) = 3.2 \text{ mm side-to-side difference}; 3 (complete sMCL tear) = 3.2 \text{ mm side-to-side difference}; 3 (complete sMCL tear) = 3.2 \text{ mm side-to-side difference}; 3 (complete sMCL tear) = 3.2 \text{ mm side-to-side difference}; 3 (complete sMCL tear) = 3.2 \text{ mm side-to-side difference}; 3 (complete sMCL tear) = 3.2 \text{ mm side-to-side difference}; 3 (complete sMCL tear) = 3.2 \text{ mm side-to-side difference}; 3 (complete sMCL tear) = 3.2 \text{ mm side-to-side difference}; 3 (complete sMCL tear) = 3.2 \text{ mm side-to-side difference}; 3 (complete sMCL tea$

 e Grading system using varus stress radiographs: normal or 1-2 (partial FCL tear) = <2.7 mm side-to-side difference; 3 (complete FCL tear) = 2.7 mm to 4.0 mm side-to-side difference.

^fBased on Outerbridge classification: 1 = softening and swelling of cartilage; 2 = partial-thickness defect <13 mm in diameter; 3 = defect >13 mm in diameter; 4 = erosion of cartilage down to the subchondral bone.

preoperative to postoperative status were statistically significant (P < .05). Outcome scores are summarized in Table 3.

PCL

ACL, FCL

Yes (PT)

F

20

We performed an additional analysis to examine whether there were any differences in acute or chronic treatment, which demonstrated no significant difference for any outcome score between those treated acutely and those treated chronically. We have included this information in Table 4.

Reoperations and Complications

Yes (HS)

Normal

None

Two patients went on to have additional ligament surgeries after sports-related reinjury to the ipsilateral knee: 1 patient had a tear of the PCL grafts and was treated with a revision double-bundle PCL reconstruction, while the other patient had a revision ACL reconstruction after a tear of the ACL graft. Both reinjuries occurred 1 year after the

TABLE 3 Patient-Reported Outcome Scores at Preoperative and Postoperative Assessment a

	$Preoperative^b$	Postoperative b	P Value
SF-12 PCS	40.5 (23.4-57.6)	56.1 (24.5-62.2)	.0008
SF-12 MCS	54.3 (18-26.2)	56.9 (38.0-69.9)	.775
WOMAC pain	5 (0-16)	0 (0-8)	.003
WOMAC stiffness	3 (0-6)	0 (0-6)	.026
WOMAC total	26.5 (13-79)	2 (0-29)	<.001
Lysholm	49.5 (11-90)	86 (48-100)	<.001
Tegner	2 (0-9)	6 (2-10)	.012
Patient satisfaction	NA	10 (5-10)	NA

^aMCS, mental health component summary; NA, not applicable; PCS, physical component summary; SF-12, Short Form-12; WOMAC, Western Ontario and McMaster Universities Osteoarthritis Index.

TABLE 4 Acute Versus Chronic Treatment Effect on Postoperative Outcome Scores a

Outcome Score	P Value		
SF-12 PCS	.909		
SF-12 MCS	.469		
WOMAC pain	.873		
WOMAC stiffness	.757		
WOMAC total	.799		
Lysholm	.935		
Tegner	.068		
Patient satisfaction	.633		

^aMCS, mental health component summary; PCS, physical component summary; SF-12, Short Form-12; WOMAC, Western Ontario and McMaster Universities Osteoarthritis Index.

index surgery. None of the patients had arthrofibrosis, infection, deep venous thrombosis, or hardware complications.

DISCUSSION

The most important finding of this study was that significantly improved functional outcomes were achieved in the adolescent population, with high patient satisfaction rates after a single-stage, multiligament reconstructive knee surgery. Despite the fact that multiligament knee injuries are devastating injuries that lead to impaired function as shown by low Tegner, Lysholm, and SF-12 scores, there is a dearth of outcomes literature in the adolescent population. As a result, our findings are particularly helpful to determine prognosis and to counsel patients in this age group on their expected outcome. This study also demonstrated that concomitant meniscal and cartilage abnormalities can further impair function in the otherwise young and active population.

These results are comparable to those of a recent study in the adolescent population¹¹ as well as earlier studies in the

adult population reporting postoperative Tegner scores of 4-5, Lysholm 83-84, and International Knee Documentation Committee (IKDC) 54-75. 10,12,22 In a systematic review, Mook et al⁴³ reported that patients treated with single-stage surgery after knee dislocations had higher odds of joint stiffness compared with patients treated with staged surgery. Levy et al, 38 however, found no difference in range of motion between the patients treated with single surgery compared with staged surgery. Our results are similar to those reported by Levy et al38 in that we noted functional improvement after a single-stage surgery, with no complications reported in the follow-up period. Therefore, this study suggests that single-stage multiligament knee reconstructive surgery with early range of motion rehabilitation is a safe procedure that improves function in the adolescent patient.

Data on meniscal and cartilage integrity in multiple knee ligament injuries are lacking. In our cohort, 11 patients (55%) had meniscal lesions and 7 (35%) had chondral lesions at the time of surgery. A high incidence of meniscal and chondral lesions in association with multiligament knee injuries is reported in the adult population.²⁵ In a cohort of 303 patients with knee dislocations, Moatshe et al⁴² reported meniscal injuries in 37.3% of the patients and cartilage injuries in 28.3%. Krych et al²⁵ reported on 121 patients with multiligament knee injuries, with 76% of patients having a meniscal or chondral injury (55\% had a meniscal tear and 48% had a chondral injury). King et al²³ reported significantly lower IKDC scores for patients with cartilage damage or combined medial and lateral meniscal tears at a mean of 6 years in 121 patients with knee dislocations. In our cohort, the prevalence of meniscal tears and chondral lesions was comparable to that of the adult population with multiligament injuries after knee dislocations, despite most of the patients in this cohort not having knee dislocations. This demonstrated that meniscal tears and chondral lesions are also common in multiligament injuries not caused by knee dislocations, thus demonstrating the seriousness of these injuries. A detailed diagnosis and treatment plan is imperative to improve outcomes in these patients.

Most of the patients in our series had medial-sided injuries. This is in accordance with previous reports of a higher prevalence of medial-sided injuries in multiligament knee injuries. Single-stage surgery is reported to facilitate early rehabilitation and is thus recommended. Biomechanical studies have reported increased forces on the ACL and PCL when the PLC was insufficient. The FCL is particularly important in unloading the cruciate ligaments by restoring varus stability. Also that failure to address all ligamentous abnormalities can lead to nonphysiologic forces and subsequent failure.

While only a subset of our patient cohort had knee dislocations, 1 of the patients in this cohort had peroneal nerve deficits. Peroneal nerve injury is reported to occur in 16% to 40% of patients with knee dislocations and is highly associated with lateral-sided injuries. In a cohort of 303 patients, Moatshe et al⁴² reported peroneal nerve injuries in 19.2% of the patients (10.9% partial and 8.3% complete deficit), while vascular injuries were reported in 5%. The

^bReported as median values and ranges.

odds of having a common peroneal nerve injury were 42 times higher among those with PLC injury than those without. The odds for popliteal artery injury were 9 times higher among those with PLC injuries than other ligament injury types. 42 The observed difference between our findings and those of Moatshe et al⁴² can be due to the fact that only a few of the patients in our cohort had knee dislocations, compared with the entire cohort studied by Moatshe et al. 42 Furthermore, although 11 of our patients (55%) had injuries to the lateral side, only 1 patient (5%) had a complete PLC injury, suggesting that the PLC injuries in this cohort were less severe. No significant difference was found in patient-reported outcomes between medial-sided and lateral-sided injuries in this cohort. King et al²² reported that patients undergoing medial-sided repair in a setting of multiligament knee injury had poorer outcomes in Lysholm and IKDC scores, based on a cohort of 56 patients at a mean follow-up of 6.5 years.

We acknowledge some limitations to our study. The sample size was small and may therefore not be powered to detect differences between groups. However, these injuries are not common, and it is difficult to generate large cohorts from a single center. The diverse injury patterns included in this cohort reflect the nature and complexity of these injuries but also made it difficult to compare groups. Moreover, we did not report objective measures of postoperative laxity, including stress radiographs or KT-1000 arthrometer testing. Similarly, postoperative radiographs were not assessed for the development of osteoarthritis or other objective measures. Last, this study has a relatively short follow-up, especially in this young patient population with injuries placing them at risk for arthritis.

In conclusion, single-stage multiligament knee reconstruction is a reliable procedure that improved knee function and patient-reported outcomes without failures at 2 years of follow-up in adolescent patients. Longer follow-up in a larger series of patients is required to determine the long-term benefits of multiligament reconstructive surgery in this patient population.

REFERENCES

- 1. Age limits and adolescents. *Paediatr Child Health*. 2003;8(9): 577-578.
- Arom GA, Yeranosian MG, Petrigliano FA, Terrell RD, McAllister DR. The changing demographics of knee dislocation: a retrospective database review. Clin Orthop Relat Res. 2014;472(9):2609-2614.
- Chahla J, Moatshe G, Dean C, LaPrade R. Posterolateral corner of the knee: current concepts. Arch Bone Joint Surg. 2016;4(2): 97-103.
- Chahla J, Nitri M, Civitarese D, Dean CS, Moulton SG, LaPrade RF. Anatomic double-bundle posterior cruciate ligament reconstruction. Arthrosc Tech. 2016;5(1):e149-e156.
- Coobs BR, LaPrade RF, Griffith CJ, Nelson BJ. Biomechanical analysis of an isolated fibular (lateral) collateral ligament reconstruction using an autogenous semitendinosus graft. Am J Sports Med. 2007; 35(9):1521-1527.
- Coobs BR, Wijdicks CA, Armitage BM, et al. An in vitro analysis of an anatomical medial knee reconstruction. Am J Sports Med. 2010;38(2): 339-347.
- Dare D, Rodeo S. Mechanisms of post-traumatic osteoarthritis after ACL injury. Curr Rheumatol Rep. 2014;16(10):448.

- Dragoo JL, Padrez K, Workman R, Lindsey DP. The effect of relaxin on the female anterior cruciate ligament: analysis of mechanical properties in an animal model. *Knee*. 2009;16(1):69-72.
- Eitzen I, Moksnes H, Snyder-Mackler L, Risberg MA. A progressive 5week exercise therapy program leads to significant improvement in knee function early after anterior cruciate ligament injury. J Orthop Sports Phys Ther. 2010;40(11):705-721.
- Engebretsen L, Risberg MA, Robertson B, Ludvigsen TC, Johansen S. Outcome after knee dislocations: a 2-9 years follow-up of 85 consecutive patients. Knee Surg Sports Traumatol Arthrosc. 2009;17(9): 1013-1026.
- Fanelli GC, Fanelli DG. Knee dislocations and PCL-based multiligament knee injuries in patients aged 18 years and younger: surgical technique and outcomes. J Knee Surg. 2016;29(4):269-277.
- Fanelli GC, Sousa PL, Edson CJ. Long-term followup of surgically treated knee dislocations: stability restored, but arthritis is common. Clin Orthop Relat Res. 2014;472(9):2712-2717.
- Flowers A, Copley LA. High-energy knee dislocation without anterior cruciate ligament disruption in a skeletally immature adolescent. *Arthroscopy*. 2003;19(7):782-786.
- Geeslin AG, LaPrade RF. Outcomes of treatment of acute grade-Ill isolated and combined posterolateral knee injuries: a prospective case series and surgical technique. J Bone Joint Surg Am. 2011; 93(18):1672-1683.
- Good L, Johnson RJ. The dislocated knee. J Am Acad Orthop Surg. 1995;3(5):284-292.
- Harner CD, Vogrin TM, Hoher J, Ma CB, Woo SL. Biomechanical analysis of a posterior cruciate ligament reconstruction: deficiency of the posterolateral structures as a cause of graft failure. Am J Sports Med. 2000;28(1):32-39.
- Hewett TE, Noyes FR, Lee MD. Diagnosis of complete and partial posterior cruciate ligament ruptures: stress radiography compared with KT-1000 arthrometer and posterior drawer testing. Am J Sports Med. 1997;25(5):648-655.
- Horst PK, LaPrade RF. Anatomic reconstruction of chronic symptomatic anterolateral proximal tibiofibular joint instability. Knee Surg Sports Traumatol Arthrosc. 2010;18(11):1452-1455.
- House CV, Connell DA, Saifuddin A. Posteromedial corner injuries of the knee. Clin Radiol. 2007;62(6):539-546.
- Jung TM, Reinhardt C, Scheffler SU, Weiler A. Stress radiography to measure posterior cruciate ligament insufficiency: a comparison of five different techniques. Knee Surg Sports Traumatol Arthrosc. 2006;14(11):1116-1121.
- Kennedy JC. Complete dislocation of the knee joint. J Bone Joint Sura Am. 1963:45:889-904.
- King AH, Krych AJ, Prince MR, Pareek A, Stuart MJ, Levy BA. Surgical outcomes of medial versus lateral multiligament-injured, dislocated knees. Arthroscopy. 2016;32(9):1814-1819.
- King AH, Krych AJ, Prince MR, Sousa PL, Stuart MJ, Levy BA. Are meniscal tears and articular cartilage injury predictive of inferior patient outcome after surgical reconstruction for the dislocated knee? Knee Surg Sports Traumatol Arthrosc. 2015;23(10):3008-3011.
- Kocher MS, Shore B, Nasreddine AY, Heyworth BE. Treatment of posterior cruciate ligament injuries in pediatric and adolescent patients. J Pediatr Orthop. 2012;32(6):553-560.
- Krych AJ, Sousa PL, King AH, Engasser WM, Stuart MJ, Levy BA. Meniscal tears and articular cartilage damage in the dislocated knee. Knee Surg Sports Traumatol Arthrosc. 2015;23(10):3019-3025.
- Kwolek CJ, Sundaram S, Schwarcz TH, Hyde GL, Endean ED. Popliteal artery thrombosis associated with trampoline injuries and anterior knee dislocations in children. Am Surg. 1998;64(12):1183-1187.
- LaPrade RF, Bernhardson AS, Griffith CJ, Macalena JA, Wijdicks CA. Correlation of valgus stress radiographs with medial knee ligament injuries: an in vitro biomechanical study. Am J Sports Med. 2010; 38(2):330-338.
- LaPrade RF, Griffith CJ, Coobs BR, Geeslin AG, Johansen S, Engebretsen L. Improving outcomes for posterolateral knee injuries. J Orthop Res. 2014;32(4):485-491.

- LaPrade RF, Heikes C, Bakker AJ, Jakobsen RB. The reproducibility and repeatability of varus stress radiographs in the assessment of isolated fibular collateral ligament and grade-III posterolateral knee injuries: an in vitro biomechanical study. *J Bone Joint Surg Am*. 2008; 90(10):2069-2076.
- LaPrade RF, Johansen S, Agel J, Risberg MA, Moksnes H, Engebretsen L. Outcomes of an anatomic posterolateral knee reconstruction. J Bone Joint Surg Am. 2010;92(1):16-22.
- LaPrade RF, Johansen S, Wentorf FA, Engebretsen L, Esterberg JL, Tso A. An analysis of an anatomical posterolateral knee reconstruction: an in vitro biomechanical study and development of a surgical technique. *Am J Sports Med*. 2004;32(6):1405-1414.
- LaPrade RF, Moulton SG, Nitri M, Mueller W, Engebretsen L. Clinically relevant anatomy and what anatomic reconstruction means. *Knee Surg Sports Traumatol Arthrosc.* 2015;23(10):2950-2959.
- LaPrade RF, Muench C, Wentorf F, Lewis JL. The effect of injury to the posterolateral structures of the knee on force in a posterior cruciate ligament graft: a biomechanical study. Am J Sports Med. 2002;30(2): 233-238.
- LaPrade RF, Resig S, Wentorf F, Lewis JL. The effects of grade III
 posterolateral knee complex injuries on anterior cruciate ligament
 graft force: a biomechanical analysis. Am J Sports Med. 1999;27(4):
 469-475
- LaPrade RF, Spiridonov SI, Coobs BR, Ruckert PR, Griffith CJ. Fibular collateral ligament anatomical reconstructions: a prospective outcomes study. Am J Sports Med. 2010;38(10):2005-2011.
- Laprade RF, Wijdicks CA. Surgical technique: development of an anatomic medial knee reconstruction. Clin Orthop Relat Res. 2012; 470(3):806-814.
- Levy BA, Dajani KA, Morgan JA, Shah JP, Dahm DL, Stuart MJ. Repair versus reconstruction of the fibular collateral ligament and posterolateral corner in the multiligament-injured knee. *Am J Sports Med*. 2010;38(4):804-809.
- Levy BA, Dajani KA, Whelan DB, et al. Decision making in the multiligament-injured knee: an evidence-based systematic review. Arthroscopy. 2009;25(4):430-438.
- Lundquist RB, Matcuk GR Jr, Schein AJ, et al. Posteromedial corner of the knee: the neglected corner. *Radiographics*. 2015;35(4): 1123-1137.
- Mayer S, Albright JC, Stoneback JW. Pediatric knee dislocations and physeal fractures about the knee. J Am Acad Orthop Surg. 2015; 23(9):571-580.
- McCarthy M, Camarda L, Wijdicks CA, Johansen S, Engebretsen L, Laprade RF. Anatomic posterolateral knee reconstructions require a popliteofibular ligament reconstruction through a tibial tunnel. Am J Sports Med. 2010;38(8):1674-1681.
- Moatshe G, Dornan GJ, Løken S, Ludvigsen T, LaPrade RF, Engebretsen L. Knee dislocations demographics and associated injuries: a prospective review of 303 patients. Orthop J Sports Med. 2017;5(5): 2325967117706521.
- Mook WR, Miller MD, Diduch DR, Hertel J, Boachie-Adjei Y, Hart JM. Multiple-ligament knee injuries: a systematic review of the timing of operative intervention and postoperative rehabilitation. *J Bone Joint* Surg Am. 2009;91(12):2946-2957.

- 44. O'Malley MP, Milewski MD, Solomito MJ, Erwteman AS, Nissen CW. The association of tibial slope and anterior cruciate ligament rupture in skeletally immature patients. *Arthroscopy*. 2015;31(1):77-82.
- 45. Outerbridge RE. The etiology of chondromalacia patellae. *J Bone Joint Surg Br.* 1961;43-B:752-757.
- 46. Robertson A, Nutton RW, Keating JF. Dislocation of the knee. *J Bone Joint Surg Br.* 2006;88(6):706-711.
- Robinson JR, Bull AM, Thomas RR, Amis AA. The role of the medial collateral ligament and posteromedial capsule in controlling knee laxity. Am J Sports Med. 2006;34(11):1815-1823.
- 48. Sankar WN, Wells L, Sennett BJ, Wiesel BB, Ganley TJ. Combined anterior cruciate ligament and medial collateral ligament injuries in adolescents. *J Pediatr Orthop*. 2006;26(6):733-736.
- Serra Cruz R, Olivetto J, Dean CS, Chahla J, LaPrade RF. Superficial medial collateral ligament of the knee: anatomic augmentation with semitendinosus and gracilis tendon autografts. *Arthrosc Tech.* 2016; 5(2):e347-e352.
- Shaw KA, Dunoski B, Mardis N, Pacicca D. Knee morphometric risk factors for acute anterior cruciate ligament injury in skeletally immature patients. J Child Orthop. 2015;9(2):161-168.
- Sims WF, Jacobson KE. The posteromedial corner of the knee: medial-sided injury patterns revisited. Am J Sports Med. 2004;32(2): 337-345.
- Spiridonov SI, Slinkard NJ, LaPrade RF. Isolated and combined grade-III posterior cruciate ligament tears treated with doublebundle reconstruction with use of endoscopically placed femoral tunnels and grafts: operative technique and clinical outcomes. *J Bone Joint Surg Am*. 2011;93(19):1773-1780.
- Sugimoto D, Myer GD, Barber Foss KD, Hewett TE. Specific exercise effects of preventive neuromuscular training intervention on anterior cruciate ligament injury risk reduction in young females: metaanalysis and subgroup analysis. Br J Sports Med. 2015;49(5):282.
- 54. Swami VG, Mabee M, Hui C, Jaremko JL. MRI anatomy of the tibial ACL attachment and proximal epiphysis in a large population of skeletally immature knees: reference parameters for planning anatomic physeal-sparing ACL reconstruction. Am J Sports Med. 2014;42(7): 1644-1651
- Vyas S, van Eck CF, Vyas N, Fu FH, Otsuka NY. Increased medial tibial slope in teenage pediatric population with open physes and anterior cruciate ligament injuries. Knee Surg Sports Traumatol Arthrosc. 2011;19(3):372-377.
- Werner BC, Yang S, Looney AM, Gwathmey FW Jr. Trends in pediatric and adolescent anterior cruciate ligament injury and reconstruction. J Pediatr Orthop. 2016;36(5):447-452.
- Wijdicks CA, Kennedy NI, Goldsmith MT, et al. Kinematic analysis of the posterior cruciate ligament, part 2: a comparison of anatomic single- versus double-bundle reconstruction. *Am J Sports Med*. 2013;41(12):2839-2848.
- Wijdicks CA, Michalski MP, Rasmussen MT, et al. Superficial medial collateral ligament anatomic augmented repair versus anatomic reconstruction: an in vitro biomechanical analysis. *Am J Sports Med*. 2013;41(12):2858-2866.
- Witz M, Witz S, Tobi E, Shnaker A, Lehmann J. Isolated complete popliteal artery rupture associated with knee dislocation: case reports. Knee Surg Sports Traumatol Arthrosc. 2004;12(1):3-6.